

The ventral route to intracranial aneurysm: from the origin towards modern transsphenoidal surgery. An historical review and current perspective*

Alberto Di Somma¹, Matteo de Notaris^{2,5}, Joaquim Enseñat³, Isam Alobid⁴, Manuel Bernal-Sprekelsen⁴, Luigi M. Cavallo¹, Alberto Prats-Galino⁵, Paolo Cappabianca¹

Rhinology 52: 197-207, 2014

DOI:10.4193/Rhino13.165

***Received for publication:**

October 3, 2013

Accepted: December 3, 2013

¹ Department of Neurosciences, Reproductive and Odontostomatological Sciences, Division of Neurosurgery, Università degli Studi di Napoli Federico II, Naples, Italy

² Department of Neuroscience, Division of Neurosurgery, "G. Rummo" Hospital, Benevento, Italy

³ Division of Neurosurgery, Hospital Clinic de Barcelona, Faculty of Medicine, Universitat de Barcelona, Barcelona, Spain

⁴ Department of Otorhinolaryngology, Rhinology Unit, Hospital Clinic de Barcelona, Faculty of Medicine, Universitat de Barcelona, Barcelona, Spain

⁵ Laboratory of Surgical Neuroanatomy (LSNA), Faculty of Medicine, Universitat de Barcelona, Barcelona, Spain

Abstract

Objective: A review of the main studies that have explored the use of the ventral pathway for treatment of intracranial aneurysms, including the recent reported extended transsphenoidal approaches.

Methods: A comprehensive literature review was performed using the PubMed database. We recovered 48 cases of cerebral aneurysms, approached via the transcervical-transclival, transoral-transclival, transfacial-transclival ventral pathways and the extended transsphenoidal route. The overall rates of complications and surgical success were evaluated and compared for both traditional ventral and transsphenoidal approaches.

Results: For traditional routes, the overall complications and surgical success rates were 74% (26/35) and 87% (13/15), respectively. For extended transsphenoidal approaches were 44% (4/9) and 78% (7/9), respectively.

Conclusion: Our paper is a reconnaissance of what has been done via "the anterior route" and a notification of the existence of this "surgical window". Present and future of cerebral aneurysm treatment is represented by the endovascular technique. A few selected cases in specialized centers, where transsphenoidal approaches with the aid of the endoscope are routinely performed, may be treated with such techniques alone or in combination with other different procedures. Further studies in large numbers of patients will be required to validate the full benefit of this approach.

Key words: cerebral aneurysms, endoscopic endonasal approaches, minimally invasive surgery, skull base surgery

Introduction

The ventral route for intracranial aneurysms was first employed in late sixties to clip a basilar artery aneurysm via a transoral-transclival approach⁽¹⁾ and it was not a coincidence that such a "peculiar" pathway for vascular surgery was successfully applied for a posterior circulation aneurysm, namely a proximal basilar

artery aneurysm. The posterior circulation has historically been viewed as an area that presents a significant access challenge, because of the operative technical difficulties and the potential surgical morbidity. First of all, it has to be reminded that in the period between 1930 and 1960, surgical treatment of posterior circulation aneurysms was only possible by indirect trapping

or parent vessel ligation and neurosurgeons were attempting direct surgical clipping of vertebrobasilar aneurysms via a transcranial route only in early sixties: Drake from Canada published his initial experience with four ruptured basilar bifurcation aneurysms in 1961⁽²⁾ and Jamieson from Australia reported 19 surgical cases in 1964⁽³⁾. He commented that "it is clear that the basilar bifurcation is no place for the faint of heart".

More recently, many authors⁽⁴⁻⁶⁾ stressed the concept that surgical access to vascular lesions behind the lower third of the clivus could be difficult by any route. However, it is possible to reach such complex anatomical areas from both the cerebellopontine angles and the transtentorial-suboccipital routes, but those aneurysms could be obscured from a vital neurovascular structure, i.e. the ventral exit of the glossopharyngeal, vagus, accessory, hypoglossal cranial nerves and from the vertebral artery (VA), posterior cerebral artery (P1 segment) and tonsillomedullary, lateral medullary, and anterior medullary segments of the posterior inferior cerebellar artery (PICA)⁽⁷⁾.

For such reason, several authors, over the past 50 years, began to plan alternative routes to get access to aneurysms arising from the midline posterior circulation. As a matter of fact, the ventral pathway was considered a reasonable alternative, because it permits direct access to the surgical field with exposure and dissection of the aneurysm from the surrounding neurovascular tissue, obviating brain retraction and obtaining an early and safe proximal and distal vascular control^(1,8-13).

More recently, with the advent of transsphenoidal surgery and, in particular, with the rapid development of the endoscopic endonasal technique, the interest in extended transsphenoidal approaches has been renewed for many pathological entities^(14,15). Particularly, the wider and panoramic view offered by the endoscope increased the versatility of the transsphenoidal approach and allowed it to be expanded to different parts of the skull base⁽¹⁶⁾. Indeed, a variety of vascular lesions, mainly posterior circulation aneurysm, have started to be approached through the transsphenoidal route, pioneered by the innovative works presented by Kassam et al. in 2006 and 2007^(17,18).

The purpose of the present contribution is to review the ventral approaches to intracranial aneurysms and to discuss its surgical results and complications over the years.

Materials and methods

A comprehensive literature review of manuscripts was performed as shown below.

Literature analysis

The search was conducted in the PubMed database using the following keywords (individually or in association): "transoral", "transcervical", "transclival", "transfacial", "transsphenoidal", "endonasal", "endoscopic" and "cerebral aneurysm". The date of the latest search was February 2013.

Selection criteria

All clinical manuscripts that approached aneurysms via the transcervical-transclival, transoral-transclival, transfacial-transclival or transsphenoidal routes were analyzed as well as their references.

Data collection

Manuscript selection was performed by two authors that independently reviewed the articles for inclusion or exclusion. No disagreements were found.

Data analysis

To calculate the overall complication rate, cases in which the authors described at least one complication, namely CSF leak, meningitis, cranial nerve injury, dysphagia, retropharyngeal mass (for example CSF collection in the retropharyngeal space), hydrocephalus, slip-out of the clip, cardiac arrest, pharyngeal wound infection, subarachnoid hemorrhage, vasospasm, mild postoperative confusion, deep venous thrombosis and death, were used. To determine the success or insuccess of the surgical performance, by means of postoperative computerized tomography (CT) or magnetic resonance (MR) or angiography, the following neuroradiological and clinical criteria have been evaluated including obliteration of the aneurysm sac, proper position of the clip and patency of the parent arteries. Overall complication and surgical success rates were calculated for papers providing all required data.

Historical background of the ventral approaches: complications, surgical results and reconstruction techniques

Pioneering work: the transoral approach

In 1966, Sano et al.⁽¹⁾ reported the first successful case of transoral-transclival coating and wrapping of an aneurysm of the proximal basilar artery, located at the lower third of the clivus, i.e. the so-called "no man's land". The authors stressed the advantages of this route in permitting dissection of the aneurysm under direct vision control without any retraction of the brain or the cranial nerves. Their patient did not report cerebrospinal fluid (CSF) leak and/or meningitis and recovered well. This pioneering report encouraged other authors to use the ventral approach in selected patients (Table 1 and 2, Figure 1).

First transcervical-transclival approaches

As previously described⁽⁸⁾, the transcervical-transclival approach is used to access lesions arising or extending into the craniovertebral junction, the lower part of the clivus up to C1. A transverse cervical incision, from the midline to the mastoid tip is performed. After dissected the underlying tissues, the clival bone can be visualized and partially removed. A midline dural incision is then made to reach the surgical target (basilar artery

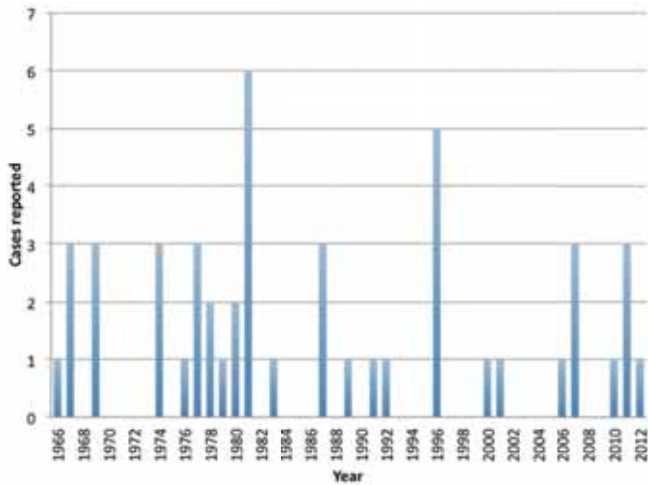

Figure 1. Graph showing 48 cases of cerebral aneurysms reported in the PudMed database and treated via the ventral route, from 1966 to 2012 (blue bars).

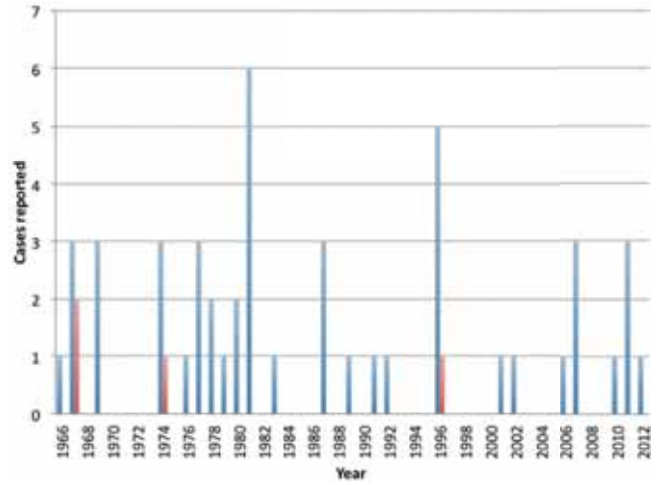

Figure 2. Graph showing the cases of aneurysms approached via the ventral route (blue bars) and cranial nerve lesion (red bars) as complication after surgery. In 1967 and 1974, the cases of cranial nerve injury were associated with transcervical-transclival approach, while the case reported in 1996 was related to trasfacial-transclival approach.

or vertebral artery aneurysm).

Between 1967 and 1976, many authors reported cases of posterior brain circulation aneurysms treated via the transcervical-transclival route (8). In his "Microsurgery applied to Neurosurgery" monograph, Yaşargil (11) described two unsuccessful ligations of posterior circulation aneurysms attacked via the transcervical-transclival route resulting in death of both patients. The most common postoperative complications were cranial nerve injury (hypoglossal nerve, XII; Figure 2), CSF leak and pharyngeal stenosis. In particular, Wissinger et al. (10) and Chou et al. (13) reported two cases of transection of the hypoglossal nerve and subsequent palsy. In those years, the skull base reconstruction technique was limited to free flaps from the pharyngeal mucosa and CSF leaks were present in the majority of cases.

Revival of the transoral-transclival approach

In the following years, the transcervical route to get access to the clival region was gradually abandoned and many authors began to manage aneurysms of the posterior circulation via the transoral-transclival route.

As described (19), the transoral-transclival approach allowed to reach the surgical target after a midline hard and soft palatal split and mobilizing each hemi-maxillae laterally (following or not a standard Le Fort I maxillotomy).

Surgical results and outcomes were in most of cases acceptable (12, 20-28). Nevertheless, Drake et al. (29), Hashi et al. (30), Saito et al. (9), Matricali et al. (31), and Hayakawa et al. (32-34) reported 5 casualties related to surgery but the most common complications were CSF leak (Figure 3) and meningitis. However, the most dangerous event was the possibility that the clip could move away

from the neck of the aneurysm. Indeed, in two cases, Saito et al. (9) and Litvak et al. (25), showed that the head of the clip was larger than the bone window in the clivus and, for this reason, the clip slipped out from the aneurysm neck, causing death of the patient in one case. Concerning the reconstruction technique, in 1979, Yamaura et al. (23) published a notable work describing the

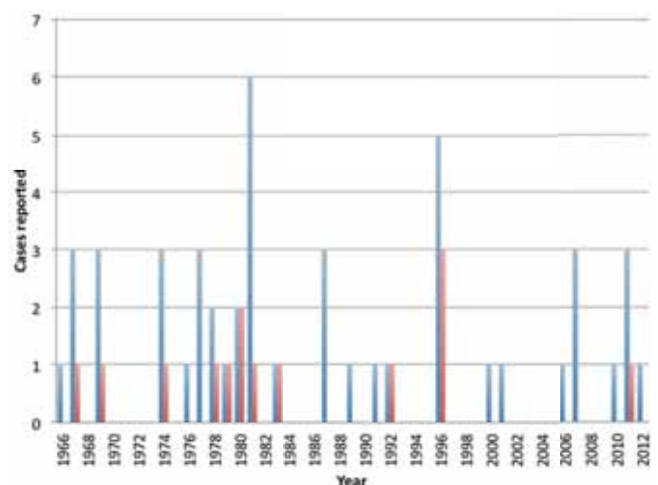

Figure 3. Graph showing the cases of aneurysms approached via the ventral route (blue bars) and cerebrospinal fluid (CSF) leak (red bars) as complication after surgery. Between 1966 and 1996, the cases of ce-rebrospinal fluid leak were related to transcervical-transclival, transoral-transclival and transfacial-transclival approaches, while the case reported in 2011 was associated with the endoscopic endonasal transclival approach.

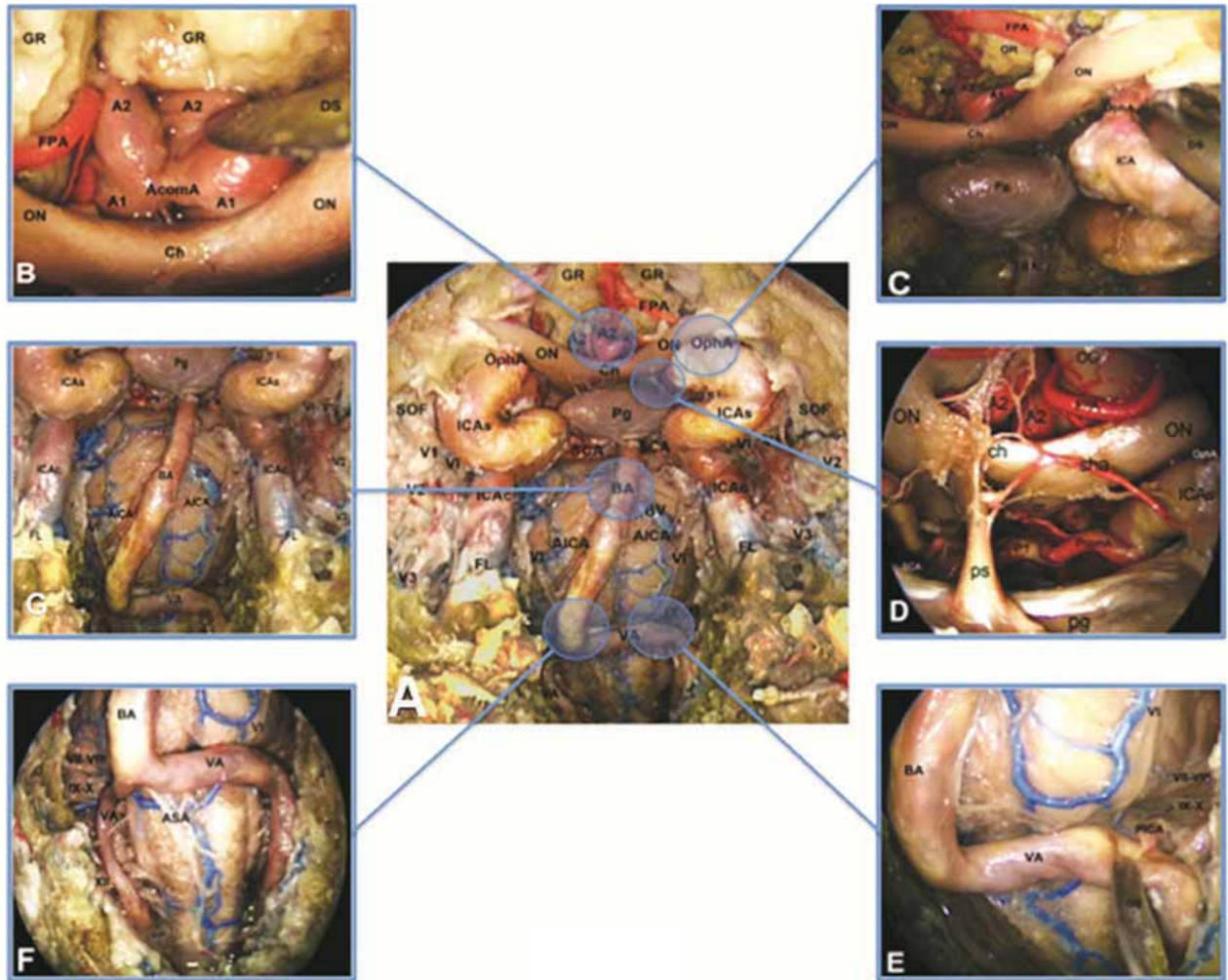

Figure 4. Anatomical picture: Dissection at the Laboratory of Surgical NeuroAnatomy of Barcelona, Spain. Vascular areas already reached via extended endoscopic endonasal approaches. Panoramic image (A) showing the main anterior and posterior circulation vessels exposed via extended endoscopic endonasal route. Close-up view of the supra-sellar area with (B) the anterior communicating artery complex, (C) the ophthalmic artery and (D) the superior hypophyseal artery; detailed images (E) of the posterior inferior cerebellar artery arising from the vertebral artery, (F) the origin of the basilar artery and (G) the basilar trunk; schematic drawing (H) showing the entire cerebral circulation as seen through the ventral endoscopic view. Ch = optic chiasm; ON = optic nerve; Pg = pituitary gland; GR = gyrus rectus; FPA = frontopolar artery; A1 = pre-communicating tract of the anterior cerebral artery; A2 = post-communicating tract of the anterior cerebral artery; AcomA (Acom) = anterior communicating artery; OphA = ophthalmic artery; ICA = internal carotid artery; ICAAs = sellar segment of the internal carotid artery; ICAc = clival segment of the internal carotid artery; FL = foramen lacerum; SOF = superior orbital fissure; VI = abducent nerve; GG = gasserian ganglion; V1 = ophthalmic branch of the trigeminal nerve; V2 = maxillary branch of the trigeminal nerve; V3 = mandibular branch of the trigeminal nerve; VII-VIII = acoustic-facial nerve bundle; IX = glossopharyngeal nerve; X = vagus nerve; XII, hypoglossal nerve; sha =



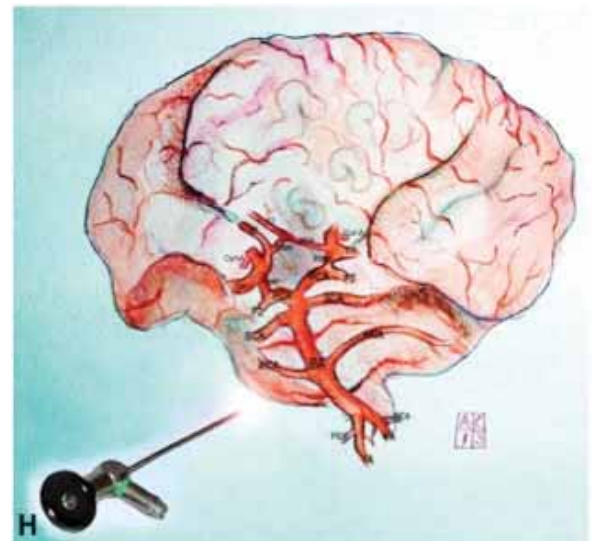

superior hypophyseal artery; PcomA (Pcom), posterior communicating artery; PCA = posterior cerebral artery; P2 = post-communicating tract of the posterior cerebral artery; SCA = superior cerebellar artery; BA = basilar artery; BV = basilar venous plexus; ASA = anterior spinal artery; VA = vertebral artery; AICA = anteriorinferior cerebellar artery; PICA = posteriorinferior cerebellar artery; DS = dissector.

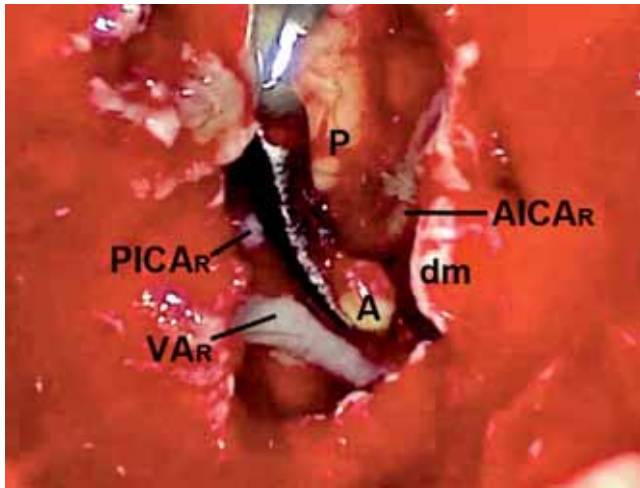

Figure 5. Endoscopic endonasal inferior transclival view of a vertebral artery-posterior inferior cerebellar artery aneurysm clipping. A = aneurysm; AICAR = right anterior inferior cerebellar artery; dm = dura mater; P = perforator arteries; PICAR = right posterior inferior cerebellar artery; VAR = right vertebral artery.



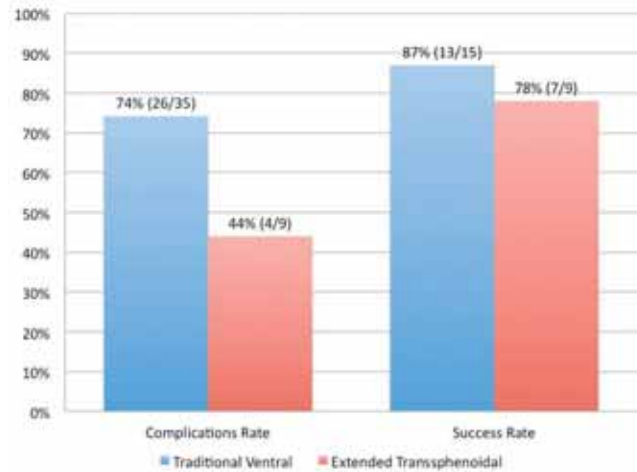

Figure 6. Graph showing the complications rate and the success rate of traditional ventral (blue bars) and extended transsphenoidal approaches (red bars), performed in order to treat cerebral aneurysms.

first report of employment of a vascularized flap for transclival-transoral approach; indeed, after the clipping of a basilar artery aneurysm, the authors repaired the postoperative CSF fistula using a rotation flap of the nasal septum mucosa, which was exploited to cover the skull base defect.

In the next years, Archer et al. ⁽³⁵⁾, de Los Reyes et al. ⁽³⁶⁾, and Crockard et al. ^(37,38) described a modification of the transoral-transclival route involving a Le Fort I osteotomy (maxillotomy) rather than splitting the soft and hard palates, offering a much improved view of the clivus. The authors achieved a reduced rate of CSF fistula thanks to the improved exposure provided by the Le Fort I osteotomy. Another notable case report was described by Crockard et al. ⁽¹⁹⁾. In their paper, the authors showed the occlusion of an aneurysm with a curved variangle McFadden clip enforced using a rotating pistol-grip aneurysm clip applicator that was especially developed for transoral vascular surgery.

Transfacial-transclival approach

In 1996, Ogilvy et al. ⁽³⁹⁾ described five patients with mid-posterior circulation aneurysms treated through a transfacial-transclival approach.

A lateral rhinotomy incision is usually made from the glabella around the lateral alar margin. After osteotomy of nasal bones and disarticulation of the septal cartilage from the ethmoid, the nose can be reflected laterally. Further dissection of the retropharyngeal mucosa permitted to perform the bone removal on the clivus. Afterwards, the dura can be opened to reach the midline target ⁽³⁹⁾.

For reconstruction, the authors used a multilayer closure including free fat grafts, septal bone, cartilage, fascia lata, fibrin glue,

and an overlying split-thickness skin graft, as well as perioperative drainage with lumbar drains and ventriculostomies. Despite these measures, three of their patients developed transient CSF leaks after nasal packs removal.

In the years following, due to frequent complications, mainly meningitis for recurrent CSF leak, the transcervical, transoral and transfacial approaches for the treatment of cerebral aneurysms were gradually discarded.

Minimally invasive approaches: transsphenoidal approaches and extended endoscopic endonasal surgery

The evolution of the transsphenoidal technique over the last decade, resulting largely from better instrumentation, surgical navigation and, perhaps most importantly, endoscopy, has lead to the extension of the approach beyond treating pituitary adenomas to the management of different skull base lesions. Indeed, during the early nineties, the endoscopic endonasal approach has been progressively accepted by neurosurgeons, and in many centers throughout the world, this route has been used following the same indications of conventional microsurgical technique. Currently, a variety of anatomical and clinical studies have demonstrated the possibility to reach different areas of the skull base ⁽⁴⁰⁻⁴³⁾.

These approaches permitted to reach the midline target passing through the sphenoid sinus, by means of a microscope or an endoscope.

For vascular surgery, extended endoscopic endonasal approaches provide excellent exposure of important anterior and posterior circulation arteries. For this reason, up to now, a total

Table 1. Clinical and operative characteristics in 39 reported patients with intracranial aneurysms treated via the “traditional” ventral routes (transcervical-transclival, transoral-transclival, transfacial-transclival), literature review.

Authors & Year	Aneurysm location & size (mm)	Clinical presentation	Approach	Post-operative imaging	Complications	Outcome
Sano et al., 1966	BA (NA)	NA	Transoral-transclival	NA	None	Full recovery
Fox et al., 1967	VA (15)	Headache, hyperactive OTR, ataxia	Transcervical-transclival	Aneurysm obliterated	CSF leak, dysphagia, re-tropharyngeal mass (CSF collection), hydrocephalus	Cranial Nerve Lesion
Wissinger et al., 1967	VA-BA (NA)	SAH	Transcervical-transclival	NA	None	Full recovery
	BA (NA)	SAH	Transcervical-transclival	Aneurysm obliterated	Hypoglossal nerve injury	Cranial Nerve Lesion
Drake et al., 1969	VA (NA)	NA	Transoral-transclival	NA	Clip extrusion	Full recovery
Yasargil, 1969	VA-BA (NA)	NA	Transcervical-transclival	NA	Hemiparesis, CSF leak? (1 pz had CSF leak)	Death
	BA (NA)	NA	Transcervical-transclival	NA	Hydrocephalus, tetraplegia, CSF leak?	Death
Chou et al., 1974	BA (10)	HH grade II, headache, transitory loss of vision, coma	Transcervical-transclival	NA	Hypoglossal nerve injury, cardiac arrest	Cranial Nerve Lesion
	BA (9)	HH grade II, headache, loss of consciousness	Transcervical-transclival	NA	Vasospasm, retropharyngeal mass	Full recovery
	BA (7)	HH grade II, seizure, pulmonary edema	Transcervical-transclival	NA	Vasospasm, CSF leak	Full recovery
Hashi et al., 1976	VA (2)	Bronchial asthma, dysphagia, dysphonia	Transoral-transclival	NA	Meningitis	Death
Takeuchi et al., 1977	VA (NA)	NA	Transoral-transclival	NA	Meningitis, hydrocephalus	Full recovery
Laine et al., 1977	AICA (NA)	NA	Transoral-transclival	NA	NA	NA
	PICA (NA)	NA	Transoral-transclival	NA	NA	NA
Drake et al., 1978	VA (NA)	NA	Transoral-transclival	NA	Meningitis, CSF leak	Death
Haselden et al., 1978	BA (NA)	NA	Transoral-transclival	NA	NA	Full recovery
Yamaura et al., 1979	BA (NA)	NA	Transoral-transclival	NA	CSF leak	Full recovery
Saito et al., 1980	VA-BA (NA)	SAH, loss of consciousness, dysdiadochokinesis	Transoral-transclival	Aneurysm obliterated	CSF leak	Full recovery
	VA-BA (NA)	SAH, lethargic, acute respiratory failure	Transoral-transclival	Aneurysm obliterated	CSF leak, meningitis, slip-out of the clip	Death
Hayakawa et al., 1981	BA-AICA (NA)	NA	Transoral-transclival	NA	None	Death
	BA-AICA (NA)	NA	Transoral-transclival	NA	Meningitis, hydrocephalus	Full recovery

Table 1. continued.

Authors & Year	Aneurysm location & size (mm)	Clinical presentation	Approach	Post-operative imaging	Complications	Outcome
Hayakawa et al., 1981	BA-AICA (NA)	NA	Transoral-transclival	NA	Hydrocephalus	Full recovery
Matricali et al., 1981	BA (NA)	SAH, headache	Transoral-transclival	Incomplete closure of the aneurysm	CSF leak	Death
	BA (NA)	SAH, headache	Transoral-transclival	NA	None	Full recovery
Litvak et al., 1981	BA (NA)	Syncope, seizure, come	Transoral-transclival	Slip-out of the clip	Slip-out of the clip	Full recovery
Hitchcock et al., 1983	VA (NA)	Collapse, loss of consciousness	Transoral-transclival	Aneurysm obliterated	CSF leak, meningitis	Full recovery
Archer et al., 1987	BA (NA)	SAH, coma	Transoral-transclival + Le Fort I	NA	None	Full recovery
	BA (NA)	HH grade I, headache, neck stiffness	Transoral-transclival + Le Fort I	NA	Pharyngeal wound infection	Full recovery
	BA (NA)	HH grade I, SAH	Transoral-transclival + Le Fort I	NA	None	Full recovery
Yamashita et al., 1989	VA-PICA (5)	SAH	Transoral-transclival	NA	Hemiparesis, meningitis	Full recovery
Crockard et al., 1991	BA-AICA (NA)	SAH, trochlear and abducent nerves palsies	Transoral-transclival + Le Fort I	Aneurysm obliterated	None	Full recovery
de Los Reyes et al., 1992	BA (NA)	Headache	Transoral-transclival + Le Fort I	Aneurysm obliterated	CSF leak	Full recovery
Ogilvy et al., 1996	BA (NA)	HH grade I, SAH	Transfacial-transclival	Aneurysm obliterated	None	Full recovery
	AICA (NA)	HH grade III, SAH	Transfacial-transclival	Aneurysm obliterated	SAH, CSF leak	Death
	PICA (NA)	HH grade II, bilateral abducent nerve palsy	Transfacial-transclival	Aneurysm obliterated	CSF leak (other 2 pz had CSF leak)	Full recovery
	VA-BA (NA)	HH grade III, abducent nerve palsy	Transfacial-transclival	Aneurysm obliterated	Delayed trochlear nerve palsy	Cranial Nerve Lesion
	BA (NA) + fusiform dilatation	HH grade II, abducent nerve palsy	Transfacial-transclival	Aneurysm obliterated	None, CSF leak	Full recovery
Stacey et al., 2000	BA-AICA (NA)	NA	Transoral-transclival	NA	NA	NA
Imamura et al., 2001	VA-PICA (3)	HH grade II, SAH, headache	Transoral-transclival	Aneurysm obliterated	None	Full recovery

HH Hunt and Hess grade, NA not available, SAH subarachnoid hemorrhage, CSF cerebrospinal fluid, OTR osteotendinous reflexes, BA basilar artery, VA vertebral artery, AICA anteriorinferior cerebellar artery, PICA posteriorinferior cerebellar artery, pz patient, * computerized tomography (CT) and/or magnetic resonance imaging (MRI) and/or arteriography

of 9 aneurysms were clipped via the nose.

In particular, as shown in Figure 4 (an anatomical and schematic picture demonstrating different vascular areas reached via extended endoscopic endonasal approaches until now; Laboratory of Surgical NeuroAnatomy of Barcelona), the transtuberulum/transplanum approach allows the exposure of the pre-communicating and post-communicating segments of the anterior cerebral arteries (A1 and A2), the anterior communicating artery (AcomA), the frontopolar arteries (FPA), the superior hypophyseal arteries (sha), the proximal segment of the ophthalmic arteries (OphA) and the supraclinoid portion of the internal carotid arteries (ICA); the sellar/parasellar approach provides an optimal visualization of the cavernous portion of the ICA and superior hypophyseal arteries (sha). The transclival approach allows the exposure of the basilar artery (BA), the posterior cerebral arteries (PCA), the posterior communicating arteries (PcomA), the superior cerebellar arteries (SCA), the anterior inferior cerebellar arteries (AICA), the vertebral arteries (VA), the posterior inferior cerebellar arteries (PICA) and the anterior spinal artery (ASA) (Figures 4 and 5).

The first case of aneurysm clipping via the nose was published in 2006 by Kassam et al. ⁽¹⁷⁾. It was a case of a large vertebral artery aneurysm that, after the endovascular trapping, was completely clipped by the endoscopic endonasal transclival approach. The dura was reconstructed with an intradural inlay Duragen graft (Integra Life Sciences, Boston, MA, USA), followed by an extradural onlay allograft plus fibrin glue and a Foley catheter balloon, inserted to provide support to the grafts and to prevent graft migration. Intranasal silastic splints were sutured in place bilaterally, and a lumbar drain was placed. The patient was discharged with an improvement of preoperative symptoms including weakness, incoordination and sensory changes.

One year later, the same group reported a case of a 56-year-old woman found to have two unruptured aneurysms: an anterior communicating artery (AComA) aneurysm and a superior hypophyseal artery (sha) aneurysm ⁽¹⁸⁾. The aneurysm was clipped by an endoscopic endonasal transtuberulum/transplanum approach and, except from a mild postoperative confusion, the patient was free of any infection and/or CSF leak.

In 2007, Kitano et al. ⁽⁴⁴⁾ reported a case of a small incidental unruptured AComA aneurysm, which was clipped via a microscopic endoscopic-assisted sublabial-transtuberulum/transplanum approach, after a subtotal removal of a macroadenoma. An autologous fascia graft was placed subdurally on the anterior cranial base to cover the dural opening and the fascial graft was sutured to the dural edges. Moreover, ceramic cement was applied to reconstruct the bony defect, reinforce the dural closure, and inhibit CSF leakage. Interestingly, Kitano et al. performed an anatomical dissection of two cadaveric heads to confirm the usefulness of the extended endoscopic endonasal approach to

expose the AcomA complex and its lesions. In the same year, Eloy et al. ⁽⁴⁵⁾ used a Weck clip (Weck Closure Systems Research, Triangle Park, NC, USA), which provided a low profile for closure, to obliterate an aneurysm of the mid-basilar trunk via a microscopic sublabial-transclival approach. For persistent fusiform dilation in the region of the aneurysm, endovascular stenting was also performed and, at the 3-month follow-up examination, the patient had made a full recovery. Moreover, Acerbi et al. ⁽⁴⁶⁾ demonstrated the use of nitinol U-Clips to reconstruct the cranial base dura in a series of 11 patients that included 1 case with a mid-basilar trunk aneurysm. One year later, Enseñat et al. ⁽⁴²⁾ managed a ruptured vertebral-posterior inferior cerebellar artery complex (VA-PICA) aneurysm, successfully treated via an endoscopic endonasal extended approach to the clival region. It was the first report of a pure endoscopically treated VA-PICA aneurysm. The aneurysm was accurately reached and successfully clipped from the parent artery. For reconstruction of the skull base defect a copolymer of l-lactic acid and glycolic acid (LactoSorb) as a bone substitute was used and, as a dural substitute, fascia lata. In detail, an inlay fascia lata graft was placed intradurally, and another large piece of the same material exceeding the size of the osseous defect was placed over it; then, a fragment of LactoSorb was wedged into the extradural space. Finally, it was placed as a Hadad-Bassagaisteguy Flap (HBF) ⁽⁴⁷⁾, fixed with an oxidized cellulose polymer and fibrin glue. A postoperative arteriogram showed proper placement of the clip, obliteration of the aneurysm, and the patency of the VA and the PICA. Seven days after surgery, the patient had a CSF rhinorrhea and underwent endoscopic endonasal repair of a CSF leak. The patient was discharged 1 month after reoperation without any neurological deficit.

In the same year, Froelich et al. ⁽⁴⁰⁾ and Germanwala et al. ⁽⁴⁸⁾ performed an endoscopic endonasal transtuberulum/transplanum surgery for aneurysms of the anterior circulation. A multilayer reconstruction technique was used in all cases and the postoperative course was uneventful.

The last report appeared in the literature in 2012 by Drazin et al. ⁽⁴⁹⁾. The authors used an expanded endoscopic endonasal-transclival approach to successfully clip a basilar trunk aneurysm and feeding arteriovenous malformation (AVM) vessel. In this case, a small straight Yaşargil mini aneurysm clip (Aesculap AG, Tuttlingen, Germany) was applied across the aneurysm using an endonasal clip applier (Sephernia Neurosurgical micro-instruments, Karl Storz, Tuttlingen, Germany) and the dural defect was repaired using a multilayer technique, with placement of the nasoseptal flap. The patient was discharged from the hospital without any neurological deficits.

Results

Forty-eight cases, mostly case reports, were included and carefully analyzed. Data about these papers are summarized in Table

1 and Table 2. Only abstracts and/or full text manuscripts in English were analyzed, with the aim of calculating complication and surgical success rates for both “traditional” ventral (transcervical-transclival, transoral-transclival, transfacial-transclival) and extended transsphenoidal (microscopic endoscopic-assisted sublabial-transtuberculum/transplanum, microscopic sublabial-transclival, extended endoscopic endonasal) approaches. As shown in Figure 6, the overall complication rate for traditional ventral approaches, namely the transcervical-transclival, the transoral-transclival and the transfacial-transclival was 74% (26/35), whereas for extended transsphenoidal approaches, i.e. the microscopic endoscopic-assisted sublabial-transtuberculum/transplanum, the microscopic sublabial-transclival, the endoscopic endonasal transclival and the endoscopic endonasal transtuberculum/transplanum, the rate was found to be 44% (4/9).

The overall surgical success rate for traditional ventral approaches was found to be 87% (13/15), while for an extended transsphenoidal surgery, it was 78% (7/9).

Discussion

The management of both ruptured and unruptured cerebral aneurysms has undergone significant evolution in the modern era. Nowadays, it can be considered as the result of a close cooperation between different specialists, i.e. the ENT surgeon, the neuroradiologist, the neurologist and the neurosurgeon⁽⁵⁰⁾. In such a combined neurovascular team, each member plays a well-defined role, offering his contribution to the final result, specifically tailored to a single patient. During the last decades, the endovascular technique has rapidly evolved thanks to the Food and Drug Administration approval of Guglielmi detachable coils in 1995, which since then allowed successful treatment of a great deal of cerebral aneurysms in many centers all over the world. In the latter half of the 1990s, as experience of endovascular techniques spread, such treatment began to displace open surgery and the International Subarachnoid Aneurysm Trial (ISAT) was set up to compare the efficacy of the two treatments^(51,52). The endovascular technique has changed the way we practice neurosurgery. Endovascular therapy has largely replaced microsurgery as the first line treatment modality for the majority of cerebral aneurysms. Recently, reconstructive endovascular treatment, including stent, stent-assisted coiling or flow diverters, has been applied to complex posterior circulation aneurysms and high viscosity liquid embolization agents have been used effectively, particularly in the treatment of distal posterior circulation aneurysms^(53,54).

The history of intracranial surgery for aneurysms is not a long one. The first direct operation on an intracranial aneurysm was performed by Dott, who wrapped a ruptured aneurysm in 1933⁽⁵⁵⁾ and the first obliterative clipping of an aneurysm was

performed by Dandy in 1938⁽⁵⁶⁾. The results of surgery improved dramatically when the operating microscope was introduced in the 1960s and its propagation in the 1970s, 1980s and 1990s greatly influenced the results of aneurysm surgery. The pterional approach first described by Yaşargil in those years, allowed an excellent exposure of the circle of Willis and the management of aneurysm affecting this anatomical region^(11,57). Since then, important intraoperative adjuncts such as micro-Doppler ultrasonography (MDU), intraoperative angiography (IOA), and near-infrared indocyanine green (ICG) video angiography have been emerging as very useful tools in vascular surgery. However, during the endovascular era, the challenge for contemporary vascular neurosurgeons is to understand the different but complementary role each treatment modality currently has to offer, and to maintain the proficiency and technical skills to deal with an emergence of complex and in many cases, recurrence of previously coiled aneurysms.

Despite these great advances made both in surgical and endovascular techniques, the complexity of some vascular lesions makes their treatment still a challenge for vascular teams, as they are associated with a high incidence of complications, which is particularly true for posterior circulating aneurysms. Indeed, reviewing the literature, it is apparent that posterior circulation aneurysms present as significant endovascular challenge to the neurointerventionalist as it does to the neurosurgeon. Historically, such vascular lesions present a difficult challenge because they are located in an exquisitely eloquent and sometimes difficult-to-reach area in the posterior cranial fossa. For such reasons starting from the late 1960's, the ventral route has been advocated as a valid alternative to reach those lesions. The ventral pathway was considered a reasonable option because it permits direct access to the surgical field obviating brain retraction and obtaining an early and safe proximal and distal vascular control. Since then, more than thirty authors report the use of transcervical-transclival, transoral-transclival, transfacial-transclival and, finally, extended transsphenoidal approaches to occlude posterior circulating aneurysms. As demonstrated by the publication of more than 45 cases in the last 50 years, the ventral pathway is an attractive and valid alternative to established neurosurgical procedures currently in use for the treatment of intracranial aneurysms.

Nowadays, the oribitozygomatic, transpetrous, retrosigmoid, or far-lateral approaches have been well recognized as preferred pathways to treat complex posterior circulation aneurysms that cannot be treated by endovascular therapy. On the other hand, traditional ventral approaches including transcervical-transclival, transoral-transclival, and transfacial-transclival routes have been gradually discharged and, actually, they can be considered seldom.

Table 2. Clinical and operative characteristics in 9 reported patients with intracranial aneurysms treated via extended transsphenoidal approaches (microscopic endoscopic-assisted sublabial-transtuberculum/transplanum, microscopic sublabial-transclival, extended endoscopic endonasal), literature review.

Authors & Year	Aneurysm location & size (mm)	Clinical presentation	Approach	Post-operative imaging	Complications	Outcome
Kassam et al., 2006	VA (11)	Left leg weakness and sensory changes	Endoscopic endonasal-transclival	Aneurysm obliterated	None	Full recovery
Kassam et al., 2007	Sha (5)	Incidental	Endoscopic endonasal transtuberculum/transplanum	Aneurysm obliterated	Mild postoperative confusion	Full recovery
Kitano et al., 2007	ACoMA (NA)	Incidental	Microscopic endoscopic-assisted sublabial-transtuberculum/transplanum	Aneurysm obliterated	None	Full recovery
Eloy et al., 2007	BA (2.5)	HH grade III	Microscopic sublabial-transclival	Persistent fusiform dilation of BA	Vasospasm, hydrocephalus	Full recovery
Acerbi et al., 2010	BA (NA) + fusiform dilatation	SAH	Microscopic sublabial-transclival	Aneurysm obliterated, reduced fusiform dilation	Vasospasm, DVT right leg, hydrocephalus	Full recovery
Ensenat et al., 2011	VA-PICA (1.2)	Headache and decreased level of consciousness	Endoscopic endonasal-transclival	Aneurysm obliterated	CSF leak, hydrocephalus	Full recovery
Froelich et al., 2011	ACoMA (7)	Incidental	Endoscopic endonasal transtuberculum/transplanum	Aneurysm obliterated	None	Full recovery
Germanwala et al., 2011	Ophthalmic (5), Paraclinoid (10)	HH grade II	Endoscopic endonasal transtuberculum/transplanum	Aneurysm obliterated	None	Full recovery
Drazin et al., 2012	BA (4), cerebellar AVM	HH grade II	Endoscopic endonasal-transclival	Partial aneurysm occlusion (1st surgery)	None	Full recovery

HH Hunt and Hess grade, NA not available, SAH subarachnoid hemorrhage, CSF cerebrospinal fluid, DVT deep venous thrombosis, ACoMA anterior communicating artery, Sha superior hypophyseal artery, BA basilar artery, VA vertebral artery, PICA posterior/inferior cerebellar artery, AVM arteriovenous malformation, * computerized tomography (CT) and/or magnetic resonance imaging (MRI) and/or arteriography.

However, in recent years, thanks to Kassam et al.⁽¹⁷⁾, some reports have been published stating that specific midline anterior and posterior circulating aneurysms not amenable to endovascular treatment could be managed via the anterior route, in particular throughout the extended endoscopic endonasal route. The evolution of the transsphenoidal technique, which was initially reserved to sellar lesions, has led in the last decades to a progressive possibility to access the different areas of the skull base. Indeed, such a route allows midline access and visibility to the suprasellar, retrosellar, parasellar and clival space while obviating brain retraction, and makes it possible to treat transsphenoidally a variety of midline skull base lesions. Particularly,

among transsphenoidal surgeries, the endoscopic endonasal pathway allows the treatment of wide range of the midline skull base region pathologies, with the advantage of a wider vision of the surgical field, less traumatism of the brain structures, lower cases of cranial nerves lesions, greater facility in the treatment of possible recurrences and reduced complications.

Applied to vascular surgery, the extended endoscopic endonasal approach offers some advantages due to the properties of the endoscope itself; it provides a wider, close-up view of the surgical field thus allowing, for selected midline vascular lesions, the achievement of a safe proximal and distal vascular control in

the majority of cases, a comfortably bimanual dissection and a close and detailed visualization of the main neurovascular structures, i.e. small perforator arteries without any brain retraction (58-60).

The endonasal route provides different advantages compared to previous approaches used. In general, it is less traumatic, as compared with the transoral pathway, and the bacterial flora of the nose is less virulent and represented than that of the oral cavity, thus reducing the risk of infection of the CSF. Moreover, the availability of broad-spectrum antibiotics with adequate CSF penetration, such as third-generation cephalosporin, allows patients to recover without complications despite clinical evidence of meningitis (39,61). Very relevant is that the time to reach the lesion is mainly focussed on the extradural space, i.e. nose or sphenoid cavity, while during classical neurosurgical approaches the main part of the procedure is aimed to reach the deep vascular territory by shifting vital neurovascular structures. Bleeding control can be seen as one of the major issues during intracranial aneurysm surgery. This is particularly challenging for endonasal approaches in which blood can obscure the main anatomical landmarks of the surgical field and dirties the endoscope lens, causing greater difficulty with visualization. Another important point during this kind of surgery is the impossibility to perform vascular by-passes and the difficulties that may be encountered for the application of proximal and distal temporary clips coupled with the room for a permanent clip. On the other hand, the development of new techniques in skull base surgery also allowed maintaining, in most cases, the same basic principles of the microsurgical technique for vascular surgery. Indeed, the endoscopic endonasal technique in selected cases can allow the achievement of a safe proximal and distal vascular control, a comfortably bimanual dissection, and a close and detailed visualization of the main neurovascular structures (especially small perforator arteries). For such reason, we consider that the same principles of microsurgical vascular repair must be strictly followed during transsphenoidal surgery.

Regarding surgical success and overall complications, as shown in the present paper, the overall surgical success seems to be comparable between "traditional" ventral approaches and extended transsphenoidal routes (87% vs. 78%). On the other hand, the overall complication rate using transsphenoidal approaches, such as the microscopic endoscopic-assisted sublabial-transstuberulum/transplanum, the microscopic sublabial-transclival, the endoscopic endonasal transclival and the endoscopic endonasal transtuberulum/transplanum, has been dramatically reduced compared to previous approaches used (44% vs. 74%).

However, the transsphenoidal surgery and, as a specific reference, endoscopic endonasal surgery, brings some disadvantages

that should be taken in consideration. The exposure provided by the approach is limited to certain anatomical skull base regions, proximal and distal vascular control may be hard in case of difficulties. Furthermore, the inability to perform a bypass graft, risk of CSF leak and the significant endoscopic skills required are other drawbacks, which could make the ventral corridor indicated only in very selected cases. Moreover, in the endonasal approach the surgical corridor is narrow, with less leaving room for the surgeon to comfortably dissect and definitively clip the aneurysm.

Finally, regarding the issue of transsphenoidal surgery applied to cerebrovascular diseases, it should be stressed that, at present, this kind of approach is still in its infancy - only 9 cases in the current literature - so we have to wait further developments, in terms of surgical technique as well as tools and reconstruction materials, to reach proper conclusions. Moreover, these are the reasons why it is not possible at present to make a comparison with the relevant open and endovascular pathways.

Another major issue emerging in recent years refers to skull base reconstruction, which continues to be a major challenge and an obstacle for the use and acceptance of the expanded endonasal approaches (62,63). A significant progress in reconstruction of dural defects has been made thanks to the description of the Hadad-Bassagasteguy flap (HBF) in 2006 (47). The HBF is a witness reconstructive technique for extensive defects of the anterior, middle, clival, and parasellar skull base and its use has resulted in a sharp decrease in the incidence of postoperative CSF leaks after endoscopic endonasal approaches.

Conclusion

Increasing technological developments have led to the application of the endoscope to cranial base and, more recently, cerebrovascular surgery. However, no doubt, aneurysm surgery is greatly advanced with the endovascular techniques and room for surgery has been and will be progressively reduced. We stress that the present and future of cerebral aneurysm treatment is the endovascular technique. With this in mind, our paper wants to be a reconnaissance of what has been done via "the anterior route" and a notification of the existence of this "surgical window", which should be sparingly used. Just a few selected cases in specialized centers, where transsphenoidal approaches are routinely performed, may be treated with such techniques alone or in combination with the other procedures.

Authorship contribution

ADS: Design, acquisition of data, analysis and interpretation of data, drafting of the manuscript, final approval of draft. MdN: Design, acquisition of data, analysis and interpretation of data, drafting and revision of the manuscript, final approval of draft. JE: Analysis and interpretation of data, revision of the manus-

cript, final approval of draft. IA: Analysis and interpretation of data, revision of the manuscript, final approval of draft. MB-S: Analysis and interpretation of data, revision of the manuscript, final approval of draft. LMC: Analysis and interpretation of data, revision of the manuscript, final approval of draft. AP-G: Design, Analysis and interpretation of data, revision of the manuscript, final approval of draft. PC: Analysis and interpretation of data, revision of the manuscript, final approval of draft.

Acknowledgement

The present paper has been partially supported by the Marató TV3 Grant Project: [411/U/2011 - TITLE: Quantitative analysis and computer aided simulation of minimally invasive approaches for intracranial vascular lesions.]

Conflicts of Interest

The authors have no personal financial or institutional interest in the devices described in this article.

References

1. Sano K, Jinbo M, Saito I. [Vertebro-basilar aneurysms, with special reference to the transpharyngeal approach to basilar artery aneurysm]. *No To Shinkei*. 1966; 18: 1197-1203.
2. Drake CG. Bleeding aneurysms of the basilar artery. Direct surgical management in four cases. *J Neurosurg*. 1961; 18: 230-238.
3. Jamieson KG. Aneurysms of the Vertebrobasilar System; Surgical Intervention in 19 Cases. *J Neurosurg*. 1964; 21: 781-797.
4. Day JD, Fukushima T, Giannotta SL. Cranial base approaches to posterior circulation aneurysms. *J Neurosurg*. 1997; 87: 544-554.
5. Gonzalez LF, Amin-Hanjani S, Bambakidis NC, Spetzler RF. Skull base approaches to the basilar artery. *Neurosurg Focus*. 2005; 19: E3.
6. Le Roux PD, Winn HR. Surgical approaches to basilar bifurcation aneurysms. *Neurosurg Clin N Am*. 1998; 9: 835-849.
7. Lister JR, Rhoton AL, Jr., Matsushima T, Peace DA. Microsurgical anatomy of the posterior inferior cerebellar artery. *Neurosurgery*. 1982; 10: 170-199.
8. Fox JL. Obliteration of midline vertebral artery aneurysm via basilar craniectomy. *J Neurosurg*. 1967; 26: 406-412.
9. Saito I, Takahashi H, Joshita H, et al. Clipping of vertebro-basilar aneurysms by the transoral transclival approach. *Neurol Med Chir (Tokyo)*. 1980; 20: 753-758.
10. Wissinger JP, Danoff D, Wisioł ES, French LA. Repair of an aneurysm of the basilar artery by a transclival approach. Case report. *J Neurosurg*. 1967; 26: 417-419.
11. Yaşargil MG. *Microsurgery applied to neurosurgery*. Stuttgart: George Thieme Verlag; 1969.
12. Drake CG. The surgical treatment of vertebral-basilar aneurysms. *Clin Neurosurg*. 1969; 16: 114-169.
13. Chou SN, Ortiz-Suarez HJ. Surgical treatment of arterial aneurysms of the vertebrobasilar circulation. *J Neurosurg*. 1974; 41: 671-680.
14. Alobid I, Ensenat J, Marino-Sanchez F, et al. Impairment of olfaction and mucociliary clearance after expanded endonasal approach using vascularized septal flap reconstruction for skull base tumors. *Neurosurgery*. 2013; 72: 540-546.
15. Ensenat J, de Notaris M, Sanchez M, et al. Endoscopic endonasal surgery for skull base tumours: technique and preliminary results in a consecutive case series report. *Rhinology*. 2013; 51: 37-46.
16. Alobid I, Ensenat J, Marino-Sanchez F, et al. Expanded endonasal approach using vascularized septal flap reconstruction for skull base tumors has a negative impact on sinonasal symptoms and quality of life. *Am J Rhinol Allergy*. 2013; 27: 426-431.
17. Kassam AB, Mintz AH, Gardner PA, et al. The expanded endonasal approach for an endoscopic transnasal clipping and aneurysmorrhaphy of a large vertebral artery aneurysm: technical case report. *Neurosurgery*. 2006; 59 (1Suppl 1): ONSE162-165.
18. Kassam AB, Gardner PA, Mintz A, et al. Endoscopic endonasal clipping of an unsecured superior hypophyseal artery aneurysm. Technical note. *J Neurosurg*. 2007; 107: 1047-1052.
19. Crockard HA, Koxsel T, Watkin N. Transoral transclival clipping of anterior inferior cerebellar artery aneurysm using new rotating applicator. Technical note. *J Neurosurg*. 1991; 75: 483-485.
20. Haselden FG, Brice JG. Transoral clivectomy; (a case report). *J Maxillofac Surg*. 1978; 6: 32-34.
21. Laine E, Allegre GE, Goutelle A, et al. [Vertebrobasilar aneurysms: selection of approach. Problem of perioperative adjuvants]. *Neurochirurgie*. 1972; 18: 317-332.
22. Laine E, Jomin M. [Indications and possibilities of the trans-bucco-pharyngeal approach in presence of an aneurysm of the vertebro-basilar confluence]. *Neurochirurgie*. 1977; 23: 307-314.
23. Yamaura A, Makino H, Isobe K, et al. Repair of cerebrospinal fluid fistula following transoral transclival approach to a basilar aneurysm. Technical note. *J Neurosurg*. 1979; 50: 834-838.
24. Hitchcock E, Cowie R. Transoral-transclival clipping of a midline vertebral artery aneurysm. *J Neurol Neurosurg Psychiatry*. 1983; 46: 446-448.
25. Litvak J, Sumners TC, Barron JL, Fisher LS. A successful approach to vertebrobasilar aneurysms. Technical note. *J Neurosurg*. 1981; 55: 491-494.
26. Imamura J, Ikeyama Y, Tsutida E, Moroi J. Transoral transclival approach for intradural lesions using a protective bone baffle to block cerebrospinal fluid pulse energy--two case reports. *Neurol Med Chir (Tokyo)*. 2001; 41: 222-226.
27. Yamashita K, Abe H, Ikota T, Tashiro T, Kamiyama H. [Transoral transclival approach to vertebral-posterior inferior cerebellar artery aneurysm. Case report]. *Neurol Med Chir (Tokyo)*. 1989; 29: 342-346.
28. Stacey RJ, Wadley JP, Kitchen N. Image-guided transoral clipping of basilar aneurysm. *Br J Neurosurg*. 2000; 14: 593-594.
29. Drake CG. Treatment of aneurysms of the posterior cranial fossa. In: Krayenbuehl H, Maspes PE, Sweet WH, editors. *Progress in Neurological Surgery Microsurgical Approach to Cerebro-Spinal Lesion*. 9. Basel, Miinchen, Paris, London, New York, Sidney: S Karger AG; 1978. p. 122-194.
30. Hashi K, Hakuba A, Ikuno H, Nishimura S. [A midline vertebral artery aneurysm operated via transoral transclival approach (author's transl)]. *No Shinkei Geka*. 1976; 4: 183-189.
31. Matricali B, van Dulken H. Aneurysm of fenestrated basilar artery. *Surg Neurol*. 1981; 15: 189-191.
32. Hayakawa T, Kamikawa K, Ohnishi T, Yoshimine T. Prevention of postoperative complications after a transoral transclival approach to basilar aneurysms. Technical note. *J Neurosurg*. 1981; 54: 699-703.
33. Hayakawa T, Kamikawa K, Ohnishi T, Yoshimine T. [Transoral transclival approach to aneurysms of the basilar artery - experience with three cases (author's transl)]. *Neurol Med Chir (Tokyo)*. 1981; 21: 477-484.
34. Hayakawa T, Yamada K, Yoshimine T. [Transoral transclival approach: anatomical and technical notes]. *No Shinkei Geka*. 1989; 17: 609-614.
35. Archer DJ, Young S, Uttley D. Basilar aneurysms: a new transclival approach via maxillectomy. *J Neurosurg*. 1987; 67: 54-58.
36. de los Reyes RA, Kantrowitz AB, Detwiler PW, et al. Transoral-transclival clipping of a giant lower basilar artery aneurysm. *Surg Neurol*. 1992; 38: 379-382.
37. Crockard HA. The transoral approach to the base of the brain and upper cervical cord. *Ann R Coll Surg Engl*. 1985; 67: 321-325.
38. Crockard H, Sen C. The transoral approach

- for the management of intradural lesions at the craniovertebral junction: review of 7 cases. *Neurosurgery*. 1991; 28: 88-98.
39. Ogilvy CS, Barker FG, 2nd, Joseph MP, et al. Transfacial transclival approach for midline posterior circulation aneurysms. *Neurosurgery*. 1996; 39: 736-742.
 40. Froelich S, Cebula H, Debry C, Boyer P. Anterior communicating artery aneurysm clipped through an endoscopic endonasal approach: Technical note. *Neurosurgery*. 2011. 68; (2 Suppl): 310-316.
 41. Lai LT, Morgan MK, Chin DC, et al. A cadaveric study of the endoscopic endonasal transclival approach to the basilar artery. *J Clin Neurosci*. 2013; 20: 587-592.
 42. Enseñat J, Alobid I, de Notaris M, et al. Endoscopic endonasal clipping of a ruptured vertebral-posterior inferior cerebellar artery aneurysm: technical case report. *Neurosurgery*. 2011; 69 (1 Suppl): onsE121-128.
 43. Di Somma A, de Notaris M, Stagno V, et al. Extended endoscopic endonasal approaches for cerebral aneurysms: anatomical, virtual reality and morphometric study. *BioMed Research International*. 2014; (in press). <http://www.hindawi.com/journals/bmri/aip/703792/>
 44. Kitano M, Taneda M. Extended transsphenoidal approach to anterior communicating artery aneurysm: aneurysm incidentally identified during macroadenoma resection: technical case report. *Neurosurgery*. 2007; 61 (Suppl 2): E299-300.
 45. Eloy JA, Carai A, Patel AB, Genden EM, Bederson JB. Combined endoscope-assisted transclival clipping and endovascular stenting of a basilar trunk aneurysm: case report. *Neurosurgery*. 2008; 62 (Suppl 1): 142-144.
 46. Acerbi F, Genden E, Bederson J. Circumferential watertight dural repair using nitinol U-clips in expanded endonasal and sublabial approaches to the cranial base. *Neurosurgery*. 2010; 67 (Suppl Operative): 448-456.
 47. Hadad G, Bassagasteguy L, Carrau RL, et al. A novel reconstructive technique after endoscopic expanded endonasal approaches: vascular pedicle nasoseptal flap. *Laryngoscope*. 2006; 116 (10): 1882-1886.
 48. Germanwala AV, Zanation AM. Endoscopic endonasal approach for clipping of ruptured and unruptured paraclinoid cerebral aneurysms: case report. *Neurosurgery*. 2011; 68 (Suppl Operative): 234-249.
 49. Drazin D, Zhuang L, Schievink WI, Mamelak AN. Expanded endonasal approach for the clipping of a ruptured basilar aneurysm and feeding artery to a cerebellar arteriovenous malformation. *J Clin Neurosci*. 2012; 19: 144-148.
 50. Lund VJ, Stammberger H, Nicolai P, et al. European position paper on endoscopic management of tumours of the nose, paranasal sinuses and skull base. *Rhinology Supplement*. 2010 (22): 1-143.
 51. Molyneux A, Kerr R, Stratton I, et al. International Subarachnoid Aneurysm Trial (ISAT) of neurosurgical clipping versus endovascular coiling in 2143 patients with ruptured intracranial aneurysms: a randomised trial. *Lancet*. 2002; 360: 1267-1274.
 52. Molyneux AJ, Kerr RS, Yu LM, et al. International subarachnoid aneurysm trial (ISAT) of neurosurgical clipping versus endovascular coiling in 2143 patients with ruptured intracranial aneurysms: a randomised comparison of effects on survival, dependency, seizures, rebleeding, subgroups, and aneurysm occlusion. *Lancet*. 2005; 366: 809-817.
 53. Brinjikji W, Murad MH, Lanzino G, Cloft HJ, Kallmes DF. Endovascular treatment of intracranial aneurysms with flow diverters: a meta-analysis. *Stroke*. 2013; 44: 442-447.
 54. Bogason ET, Patel AS, Cockroft KM. Endovascular Embolization by Parent Artery Reconstruction of a Symptomatic Fusiform Posterior Cerebral Artery Aneurysm Using Onyx HD-500: A Neurointerventional Report. *J Neuroimaging*. 2013; 23: 518-522.
 55. Dott N. Intracranial aneurysms. Cerebral arterio-radiography: Surgical treatment. *Edin Med J*. 1933; 1933: 219-234.
 56. Dandy WE. Intracranial Aneurysm of the Internal Carotid Artery: Cured by Operation. *Ann Surg*. 1938; 107: 654-659.
 57. Yaşargil MG. *Microneurosurgery*. Stuttgart: George Thieme Verlag; 1984. 215-33 p.
 58. Cappabianca P, Cavallo LM, de Divitiis E. Endoscopic endonasal transsphenoidal surgery. *Neurosurgery*. 2004; 55: 933-941.
 59. de Divitiis E, Cappabianca P, Cavallo LM. Endoscopic transsphenoidal approach: adaptability of the procedure to different sellar lesions. *Neurosurgery*. 2002; 51: 699-707.
 60. Spencer WR, Das K, Nwagu C, et al. Approaches to the sellar and parasellar region: anatomic comparison of the microscope versus endoscope. *Laryngoscope*. 1999; 109: 791-794.
 61. Kono Y, Prevedello DM, Snyderman CH, et al. One thousand endoscopic skull base surgical procedures demystifying the infection potential: incidence and description of postoperative meningitis and brain abscesses. *Infect Control Hosp Epidemiol*. 2011; 32: 77-83.
 62. Mascarenhas L, Moshel YA, Bayad F, et al. The transplanum transtuberculum approaches for suprasellar and sellar-suprasellar lesions. Avoidance of CSF leak and lessons learned. *World Neurosurg*. 2013. pii: S1878-8750(13)00297-0.
 63. Cappabianca P, Di Somma A, de Notaris M. *Rerum magistra experientia est: The evolution of modern endoscopic endonasal skull base surgery and reconstruction techniques*. *World Neurosurg*. 2013. pii: S1878-8750(13)00557-3.

Isam Alobid
Rhinology Unit and Smell Clinic
Dept of Otorhinolaryngology
Hospital Clínic
Universitat de Barcelona
c/ Villarroel, 170
Barcelona 08036
Spain
TEL: +34-932-279 872
FAX: +34-932-275 050
E-mail: isamalobid@gmail.com