Natural history of incidental paranasal sinus Fungal Balls (FB)

Evidence from a decade-long imaging-based cohort



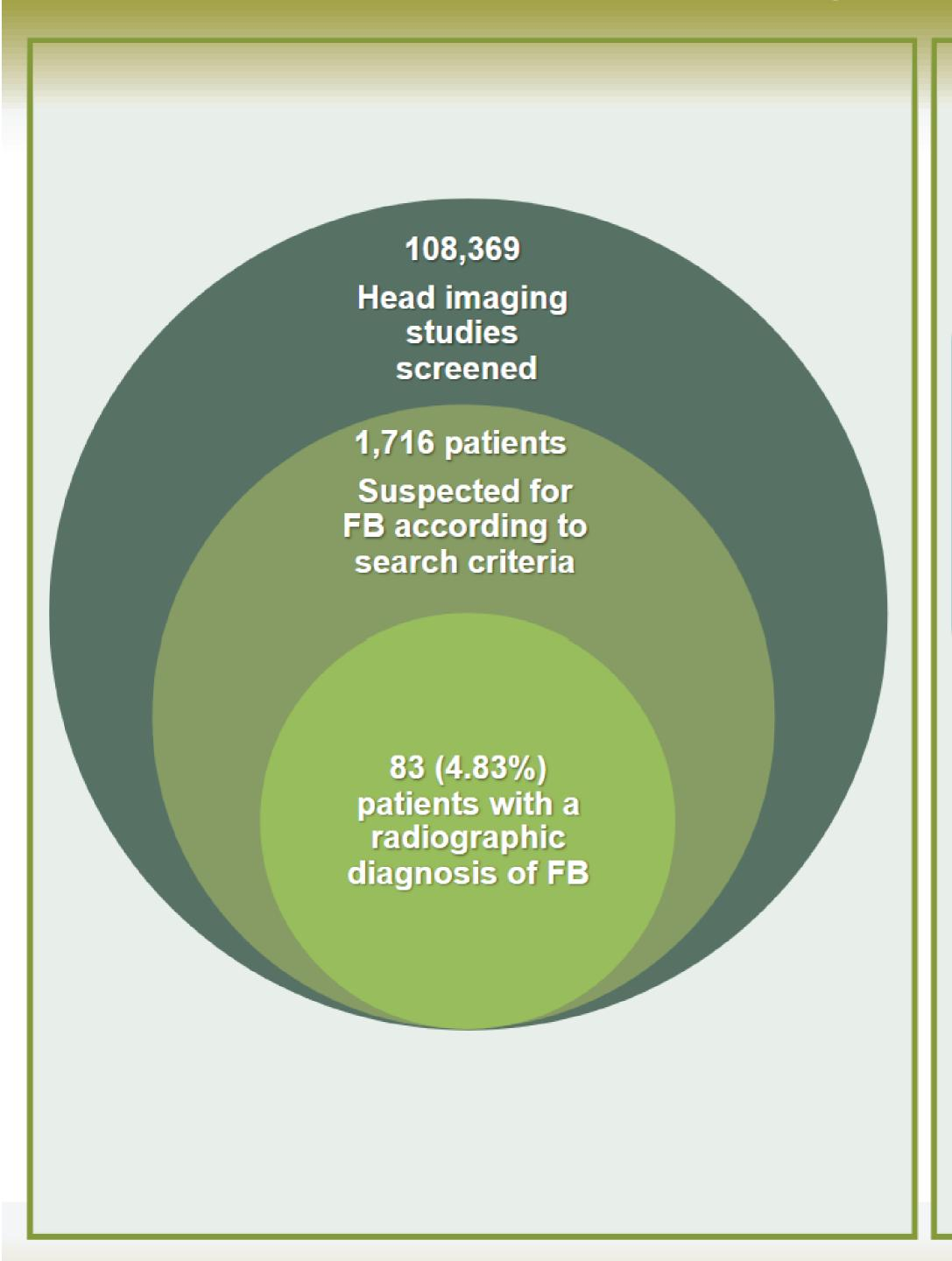

- Mean age 78.3 years; median follow-up time 5 years
- 50.6% maxillary sinus > 43.4% sphenoid sinus involvement





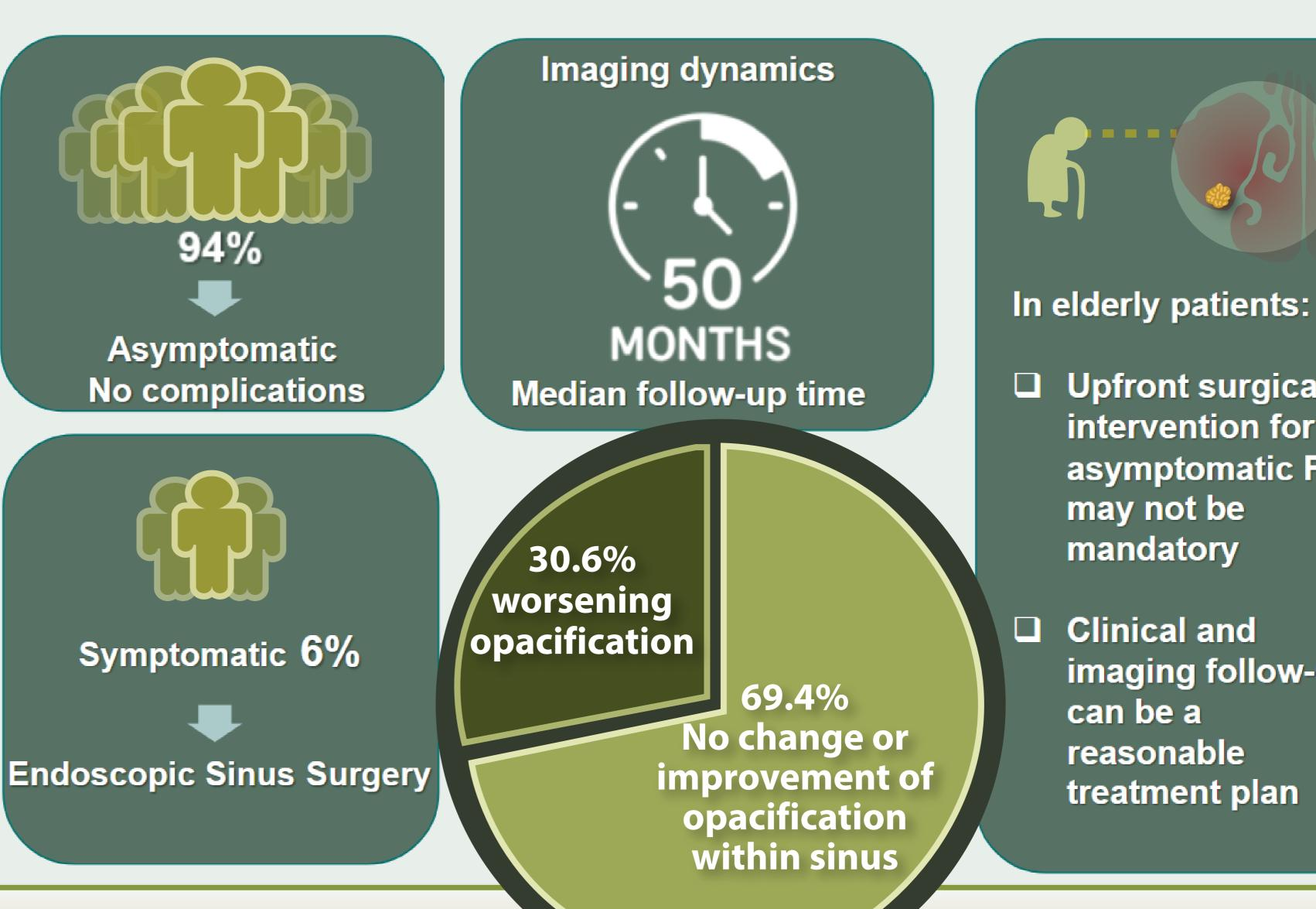

Upfront surgical

intervention for

may not be

mandatory

Clinical and

reasonable

treatment plan

can be a

asymptomatic FB

imaging follow-up